



The Obturator Nerve

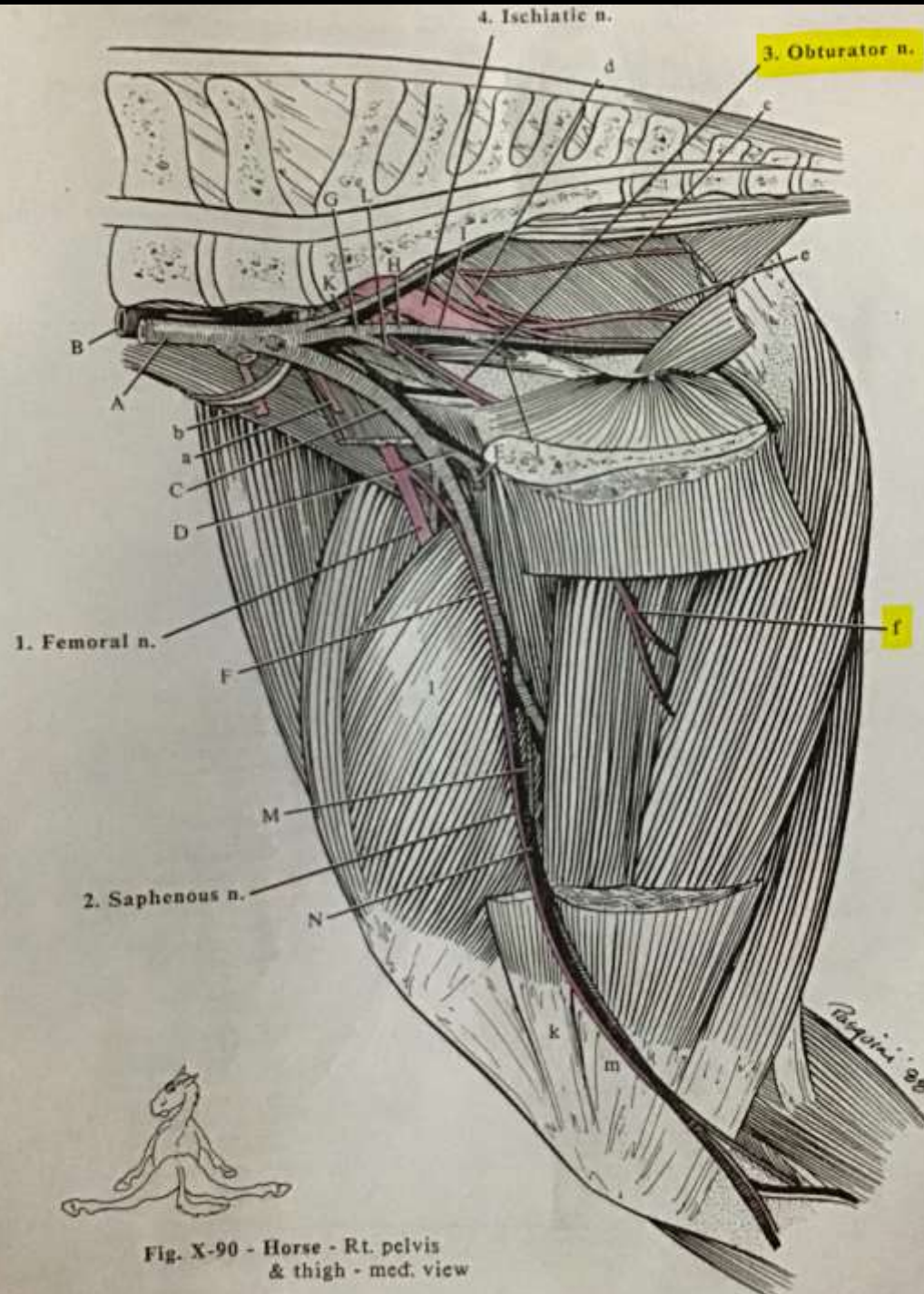

Fig. X-90 - Horse - Rt. pelvis & thigh - med. view

Gives Motor Innervation to:

- The adductor muscles of the hindlimb:
 - ✓ Adductor m.
 - ✓ Pectineous m.
 - ✓ Gracilis m
 - ✓ External obturator m.